PROVA 1

Uomo, 70 anni

Clinica: dolore addominale fianco destro
da 15-20 gg



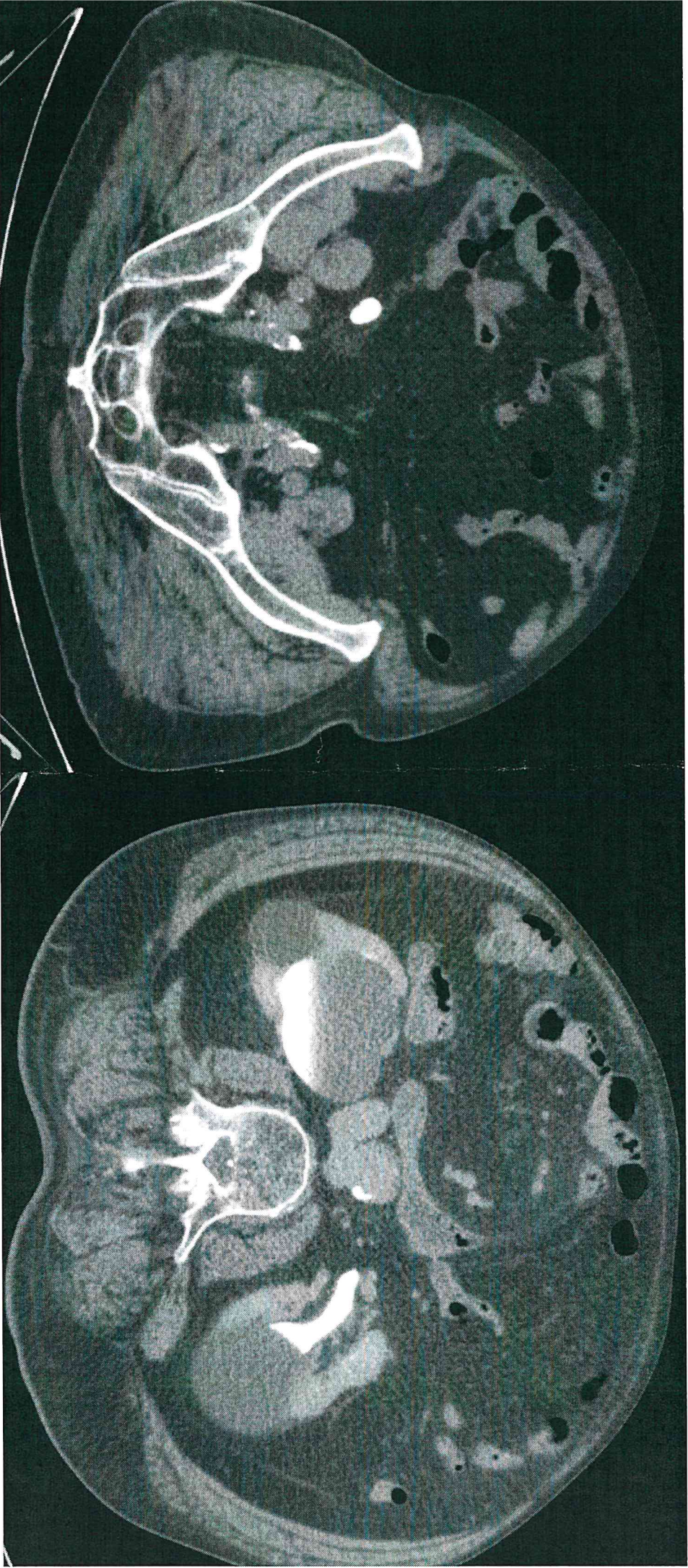

NO MDC

TARD post mdc

PROVA 2

Uomo, 31 anni

Clinica: Politrauma

Risposta emodinamica tipo A

ECOFAST versamento periepatico

disomogeneità milza



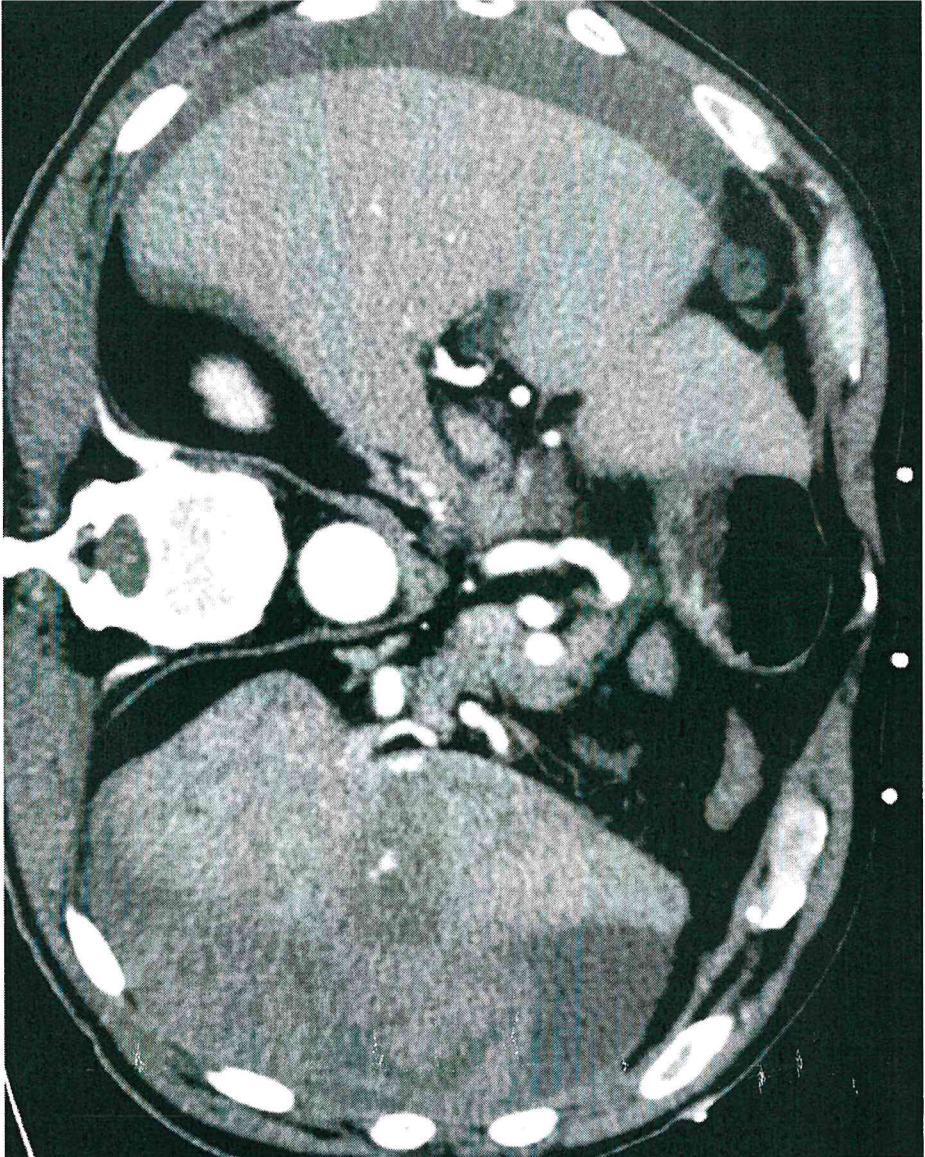

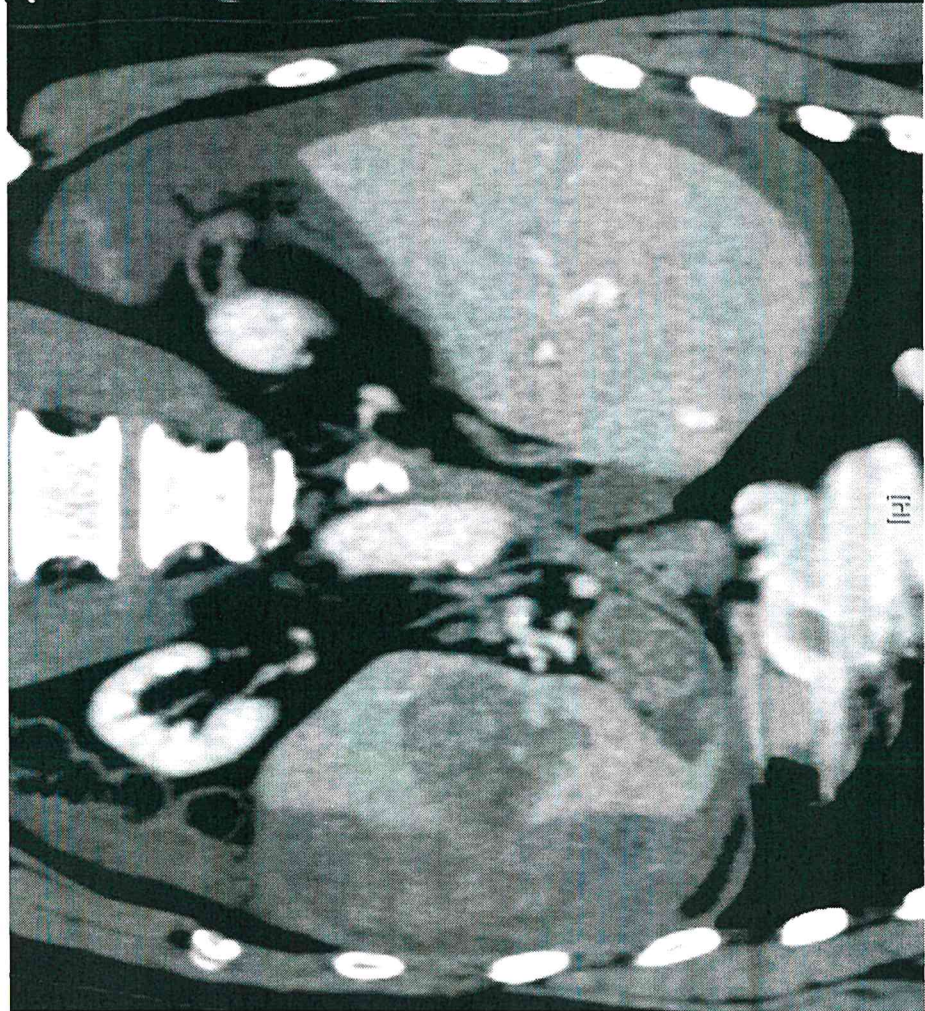

PROVA 3

Donna, 54aa.

Clinica: dolore addominale

Lab: rialzo enzimi epatici e pancreatici

